


An unusual umbilical venous connection to a left posterior intercostal vein

cambridge.org/cty

Antonio Madrid-Pinilla^{1,3} , Diana Zambrano-Benavides¹ and Juan C Quintero^{2,3}

Brief Report

Cite this article: Madrid-Pinilla A, Zambrano-Benavides D, and Quintero JC (2021). An unusual umbilical venous connection to a left posterior intercostal vein. *Cardiology in the Young*, page 1 of 4. doi: [10.1017/S1047951121002213](https://doi.org/10.1017/S1047951121002213)

Received: 18 February 2021

Revised: 28 April 2021

Accepted: 18 May 2021

Keywords:

Absent ductus venosus; foetal cardiomegaly; foetal heart failure

Author for correspondence:

Antonio Madrid-Pinilla, MD, Department of Pediatrics, Division of Pediatric Cardiology, Valle University, Calle 5 No. 36-08, Piso 5. Cali-Valle del Cauca, Colombia.
Tel: +57(2) 558-7004; Fax: +572- 5587004.
E-mail: antonio.madrid@correounivalle.edu.co

¹Division of Pediatric Cardiology, Department of Pediatrics, Section of Fetal Cardiology, Valle University, Cali-Valle del Cauca, Colombia; ²Department of Obstetrics and Gynecology, Section of Fetal Cardiology, Valle University, Cali-Valle del Cauca, Colombia and ³Department of Obstetrics and Gynecology, Program of Fetal Cardiology, Evaristo García, del Valle University Hospital, Cali-Valle del Cauca, Colombia

Abstract

A foetal echocardiogram, in a 27-week foetus referred for cardiomegaly, demonstrated dextrocardia, absence of the ductus venosus, and an unrestricted unusual umbilical venous drainage to a left posterior intercostal vein, which continued to left hemiazygos vein and drained into the coronary sinus. Progressive cardiomegaly led to early delivery. To the best of our knowledge, no case with similar umbilical venous drainage has been previously reported.

Background

An absent ductus venosus is a rare vascular abnormality of unknown aetiology with an estimated prevalence of about 1 in 2500 early pregnancy ultrasounds.¹ Current absent ductus venosus reports comprise a variety of umbilical vein connections including to the portal sinus, right atrium, coronary sinus, inferior vena cava, and iliac veins.^{2,3} Prognosis of an absent ductus venosus varies from uncomplicated to foetal demise, which is influenced by the degree of heart failure and the presence of chromosomal, cardiac, and extracardiac abnormalities.^{1–5} The degree of heart failure varies from mild cardiomegaly to foetal hydrops and may be related to the site of drainage and the presence or absence of venous pathway restriction.^{2–5} After birth, umbilical venous drainage ceases and, in the absence of significant associated abnormalities, congestive heart failure improves with adequate management.

Case report

A 27-year-old pregnant woman at 27-week gestation was referred for a foetal cardiac evaluation because of cardiomegaly found on obstetric ultrasonography. The foetal echocardiogram demonstrated situs solitus, dextrocardia, absent ductus venosus with an unusual and unrestricted umbilical venous pathway. The umbilical venous flow drained into the left posterior intercostal vein and then into the hemiazygos vein. The hemiazygos vein was dilated for a short segment and subsequently drained into a very dilated coronary sinus (Fig 1a–d, and video clips 1 and 2). The unusual venous pathway showed unrestricted flow from the umbilical vein to the coronary sinus (Fig 1e, and video clips 1 and 2). There was cardiomegaly with a cardiothoracic ratio of 55% by area and a 4 mm circumferential pericardial effusion, the systolic function was qualitatively normal. Because of cardiomegaly and pericardial effusion, we administered a course of maternal steroids for foetal lung maturation and initiated plans for delivery at a neonatal cardiac centre. As cardiomegaly increased (up to 60% cardiothoracic area ratio), the pericardial effusion enlarged, and a non-reassuring foetal assessment developed, the foetus was delivered via caesarean section at 30-week gestation.

At delivery, the newborn was hypotonic, cyanotic, heart rate at 150 bpm, not crying, and Apgars were 5 at 1 mi and 6 at 5 min; there was no response to positive pressure ventilation via mask. The patient was stabilised after orotracheal intubation and was transferred to the newborn ICU. At arrival to the NICU, the patient required chest compressions for bradycardia at 40 bpm with good response. One dose of surfactant was administered. Physical exam in the NICU showed no obvious dysmorphic features, the oxygen saturation was 86% with a FiO₂ of 100%. Arterial blood gases reported pH 7.14, PCO₂ 70 mmHg, PO₂ 33 mmHg, SO₂ 71.3%, HCO₃ 19.1, base excess –6.5, lactate 1.2. Umbilical arterial and venous lines were inserted and inotropic support with dobutamine was administered during the first hours of life.

The initial chest X-ray demonstrated dextrocardia, cardiomegaly, and the umbilical venous line tip at the 6th left posterior intercostal space (Fig 2a). For additional clarification, Fig 2b illustrates the normal drainage of the left posterior intercostal veins to the hemiazygos

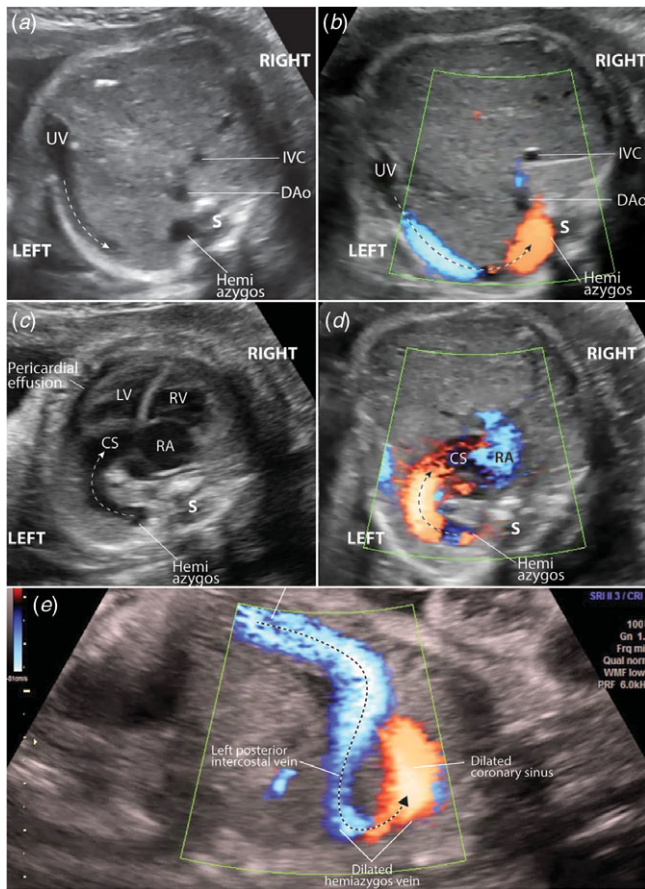

Figure 1. Foetal echocardiogram. (a) Transverse view of the foetal abdomen and (b) at the same level with colour Doppler showing the umbilical venous pathway into a left intercostal vein (broken arrows), and the dilated hemiazygos vein segment. (c) Transverse view at the level of the four-chamber view showing an arch (broken arrow) connecting the dilated hemiazygos vein to the very dilated CS. Note also the cardiomegaly and the cardiac apex pointing towards the right. (d) Colour Doppler of the flow from the dilated hemiazygos vein to the very dilated CS. (e) Sagittal view of the foetal abdomen and chest showing the unrestricted flow through the unusual pathway between the umbilical vein and the dilated coronary sinus (broken arrow). Note the dilated left posterior intercostal vein and hemiazygos vein segment. DAo=descending aorta; IVC=inferior vena cava; LV=left ventricle; RA=right atrium; RV=right ventricle; S=spine; UV=umbilical vein.

system; it may help better visualise the unusual venous pathway, the dilatation of a segment of the hemiazygos vein, as shown in Figure 1, and the umbilical venous catheter pathway seen in the chest X-ray, as shown in Fig 2a.

The initial neonatal echocardiogram showed situs solitus, dextrocardia, normal left ventricular systolic function, right atrial and right ventricular enlargement, severe tricuspid valve regurgitation with suprasystemic pulmonary hypertension, bidirectional foramen ovale and ductus arteriosus shunting, and a dilated coronary sinus. There were no other cardiac or extracardiac abnormalities. The cerebral ultrasound was normal.

The patient showed progressive improvement with mechanical ventilation. An echocardiogram on the third day of life

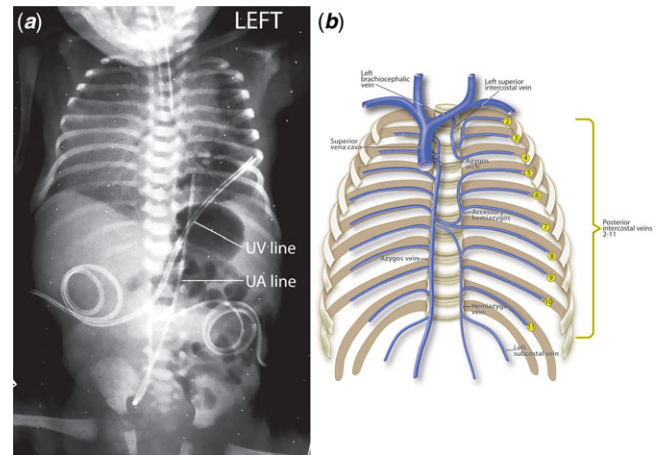

Figure 2. (a) Chest and abdomen radiograph showing the dextrocardia and cardiomegaly, and the position of the UV and UA lines. Note the tip of the UV line at the 6th left rib. (b) Diagrammatic representation of the normal azygos and hemiazygos venous systems. Note the drainage of the left intercostal veins to the hemiazygos system.

showed subsystemic pulmonary hypertension with only mild flattening of the ventricular septum, mild tricuspid valve regurgitation, and low velocity, mainly left-to-right shunt at the ductus. The patient was extubated and placed on nasal canula O₂ at 1 week of age and was subsequently discharged home on supplemental oxygen at 3 weeks of age. The oxygen was discontinued at 1 month of age. The patient was doing well at the last follow-up at 3 months of age.

Discussion

Without a normal ductus venosus, the umbilical venous flow develops alternative pathways to the right atrium. Alternative pathways that lack flow restriction, a normal feature of the ductus venosus, may lead to foetal cardiac volume overload, foetal hydrops, and postnatal clinical compromise.¹⁻⁵ Table 1 summarises the sonographic and clinical data of 12 foetuses from previous publications with abnormal umbilical venous connection to the right atrium.^{2,6,7} Our case of an unusual unrestricted alternate pathway via the hemiazygos system led to significant prenatal and postnatal pathology. However, prompt caesarean section delivery in a neonatal cardiac centre resulted in an excellent outcome.

In conclusion, to the best of our knowledge, this is the first absent ductus venosus report describing the illustrated, unusual umbilical venous pathway. It is important to detect such anomalies early to decide about the management and the prognosis of the foetus. After birth, umbilical venous drainage ceases and, in the absence of significant associated abnormalities, congestive heart failure improves with adequate management. The case underscores the need for comprehensive foetal cardiomegaly evaluation and the importance of prenatal diagnosis of significant cardiovascular malformations that, with prenatal planning, are best cared for in a centre with neonatal cardiology and intensive care services.

Table 1. Sonographic and clinical data of 12 fetuses with abnormal umbilical venous connection to the right atrium.

Case	GA, weeks	Indication for foetal echo	Venous connections	Foetal echocardiogram	Postnatal findings	Outcome
1	30	Cardiomegaly ²	UV to PS, venous channel from PS to RA	Cardiomegaly, hypertrophy, CT ratio 0.75, tricuspid regurgitation, pericardial effusion, dilated UV	Persistent portosystemic shunt, cardiomegaly, hypertrophy	CD at 33 weeks, BW 1.8 kg, doing well after shunt embolisation
2	33	Tortuous UV ²	UV to RA	Cardiomegaly, CT ratio 0.45	Mild cardiomegaly	Delivery at 39 weeks, BW 2.77, doing well
3	21	Structural cardiac anomalies ⁶	Traversing in between liver and diaphragm to RA	Atrioventricular septal defect, double-outlet right ventricle, cardiomegaly.	Tracheoesophageal fistula, esophageal atresia.	CD at 30 weeks BW 1.32 kg Died on day 2.
4	21	Structural cardiac anomalies ⁶	Through liver to RA	VSD, common arterial trunk from right ventricle, cardiomegaly, pericardial effusion.	Normal karyotype.	CD at 30 weeks BW1.4 kg Died in infancy after cardiac surgery.
5	24	Cardiomegaly ⁶	Through liver to RA	Tricuspid and mitral regurgitation, cardiomegaly		Delivery at 39 weeks 3.1 kg. Alive and well.
6	20	Structural cardiac anomalies ⁶	Through liver to RA	Hypoplastic left heart and left lung, double-outlet right ventricle, right ventricular hypertrophy coarctation of aorta.	Duodenal atresia, imperforate anus. Normal karyotype.	Delivery at 34 weeks. Died after 35 min.
7	27	Cardiomegaly ⁶	Through liver to RA	Normal cardiac structure		Delivery at 38 weeks BW 3.4 kg. Alive and well.
8	34	Cardiomegaly ⁶	Through liver to RA	Oligohydramnios		IUD at 39 weeks
9	29	Cardiomegaly ⁶	Traversing in between liver and diaphragm to RA	Polyhydramnios, duodenal atresia		Delivery at 34 weeks BW 1.6 kg. Alive and well after corrective surgery.
10	31	Previous baby with CHD ⁶	Through liver to RA	Cardiomegaly		Delivery at 37 weeks BW 3.1 kg. Alive and well.
11	20	Cardiomegaly ⁶	Traversing in between liver and diaphragm to the left atrium	Left superior vena cava, draining into the CS. Bilateral superior vena cava, cardiomegaly.	Normal Karyotype.	Delivery at 38 weeks BW 2.58 kg. Alive and well.
12	24	Cardiomegaly ⁷	UV to the enlarged CS to RA	Situs solitus, very large CS. A very large left-sided UV, draining directly to the CS. A persistent left superior vena cava, draining into the CS.	Normal Karyotype. Absence of the left hepatic vein.	Delivery at 35 weeks BW 2.65kg. Alive and well.

BW = birth weight; CD = caesarean delivery; CMV = cytomegalovirus; CS = coronary sinus; CT = cardiothoracic; GA = gestational age at first foetal echocardiogram; IUD = intrauterine death; IVC = inferior vena cava; PDA = patent ductus arteriosus; PS = portal sinus; RA = right atrium; UV = umbilical vein; and VSD = ventricular septal defect

Acknowledgements. The authors want to thank Drs William N. Evans and Ruben J. Acherman from the Children's Heart Center in Las Vegas, Nevada for their critical review of the manuscript, illustrations, and valuable editorial comments.

Financial support. This research received no specific grant from any funding agency, commercial, or not-for-profit sectors.

Conflict of interest. None.

Ethical standards. The authors assert that this work is exempt from Institutional Review Board for informed consent and approval.

Supplementary material. To view supplementary material for this article, please visit <https://doi.org/10.1017/S1047951121002213>.

References

1. Staboulidou I, Pereira S, De Jesus Cruz J, Syngelaki A, Nicolaidis KH. Prevalence and outcome of absence of ductus venosus at 11 +0 to 13 +6 weeks. *Fetal Diagn Ther* 2011; 30: 35–40.
2. Acherman RJ, Evans WN, Galindo A, et al. Diagnosis of absent ductus venosus in a population referred for fetal echocardiography. *J Ultrasound Med* 2007; 26: 1077–1082.
3. Pacheco D, Brandão O, Montenegro N, Matias A. Ductus venosus agenesis and fetal malformations: what can we expect? – a systematic review of the literature. *J Perinat Med* 2019; 47: 1–11.
4. Acherman RJ, Rollins RC, Castillo WJ, Evans WN. Stenosis of alternative umbilical venous pathway in absence of the ductus venosus. *J Ultrasound Med* 2010; 29: 1227–1231.
5. Maruotti GM, Saccone G, Ciardulli A, Mazzarelli LL, Berghella V, Martinelli P. Absent ductus venosus: case series from two tertiary centres. *J. Matern Neonatal Med* 2018; 31: 2478–2483.
6. Sau A, Sharland G, Simpson J. Agenesis of the ductus venosus associated with direct umbilical venous return into the heart – case series and review of literature. *Prenat Diagn* 2004; 24: 418–423.
7. Perles Z, Nir A, Nadjari M, Ergaz Z, Raas-Rothschild A, Rein AJ. Absent ductus venosus in the fetus: review of the literature and first report of direct umbilical venous drainage to the coronary sinus. *Fetal Diagn Ther* 2003; 18: 247–251.